
| RESEARCH ARTICLE**Comparative Analysis of T2 and T1 MRI for Coronary Artery Disease Detection****Ahmad Nusairat¹ ✉, Mohammad Al-Mansi², Mohammed Abu-Nukta³ and Mustafa Abuelsamen⁴**¹²³⁴*Faculty of Medicine, Jordan University of Science and Technology***Corresponding Author:** Ahmad Nusairat, **E-mail:** annusairat19@med.just.edu.jo

| ABSTRACT

Coronary artery disease (CAD) remains a significant contributor to global mortality. Non-invasive imaging modalities are indispensable for the diagnosis and management of CAD. Magnetic Resonance Imaging (MRI) has emerged as a promising tool due to its inherent lack of ionizing radiation and its capacity to provide detailed anatomical and functional insights. This article presents a comprehensive review of the current literature, comparing the utilization of T2 and T1 MRI techniques in CAD detection. We highlight the advantages, limitations, and specific clinical applications of each modality. T1 MRI with contrast enhancement excels in visualizing coronary artery walls and plaques, assessing myocardial perfusion, and detecting scarring. In contrast, T2 MRI, without the need for contrast agents, is invaluable for detecting myocardial edema, a key indicator in the diagnosis of acute myocardial infarction. The selection between T2 and T1 MRI should be judiciously based on the specific clinical question and patient considerations.

| KEYWORDS

Coronary artery disease, MRI, T2-weighted imaging, T1-weighted imaging, myocardial infarction, Plaque characterization

| ARTICLE INFORMATION**ACCEPTED:** 09 August 2024**PUBLISHED:** October 29, 2024**DOI:** 10.61424/ijmhr.v1.i1.100

1. Introduction

Coronary artery disease (CAD), characterized by the narrowing or blockage of coronary arteries, continues to be a leading cause of morbidity and mortality worldwide [1]. Early and accurate diagnosis of CAD is paramount for effective management and improved patient outcomes. Non-invasive imaging modalities are essential in this process, allowing clinicians to visualize and assess the extent of coronary artery stenosis, plaque morphology, and myocardial perfusion.

Magnetic Resonance Imaging (MRI) has emerged as a compelling non-invasive alternative to conventional angiography, offering several advantages, notably the absence of ionizing radiation and the ability to provide comprehensive anatomical and functional data [2]. Among the diverse MRI techniques available, T2 and T1-weighted imaging each possess unique properties and applications in the context of CAD.

This article aims to provide a rigorous comparison of T2 and T1 MRI techniques for the detection and evaluation of CAD, focusing on their respective advantages, limitations, and specific clinical indications. By understanding the strengths and weaknesses of each approach, clinicians can make informed decisions about the most suitable imaging modality for individual patients, ultimately contributing to improved CAD diagnosis and management.

2. Methodology

A systematic search of relevant literature was conducted using PubMed, Scopus, and Web of Science databases. The search terms encompassed "coronary artery disease," "MRI," "T2-weighted imaging," "T1-weighted imaging," "myocardial infarction," and "plaque characterization." Studies comparing the diagnostic accuracy, advantages, and limitations of T2 and T1 MRI for CAD detection were included.

The literature review elucidates the complementary roles of T2 and T1 MRI in CAD evaluation. T2-weighted imaging, sensitive to water content, is particularly adept at detecting myocardial edema, a hallmark of acute myocardial infarction [3]. It can also provide some insight into plaque composition, although its ability to visualize coronary artery walls and plaques is limited compared to T1 MRI. T1-weighted imaging, with the use of contrast agents, excels in visualizing coronary artery walls and plaques, facilitating accurate assessment of stenosis severity and plaque morphology [4]. Moreover, T1 MRI enables the evaluation of myocardial perfusion and the detection of myocardial scarring or fibrosis [5].

3. Comparison of T2 and T1 MRI



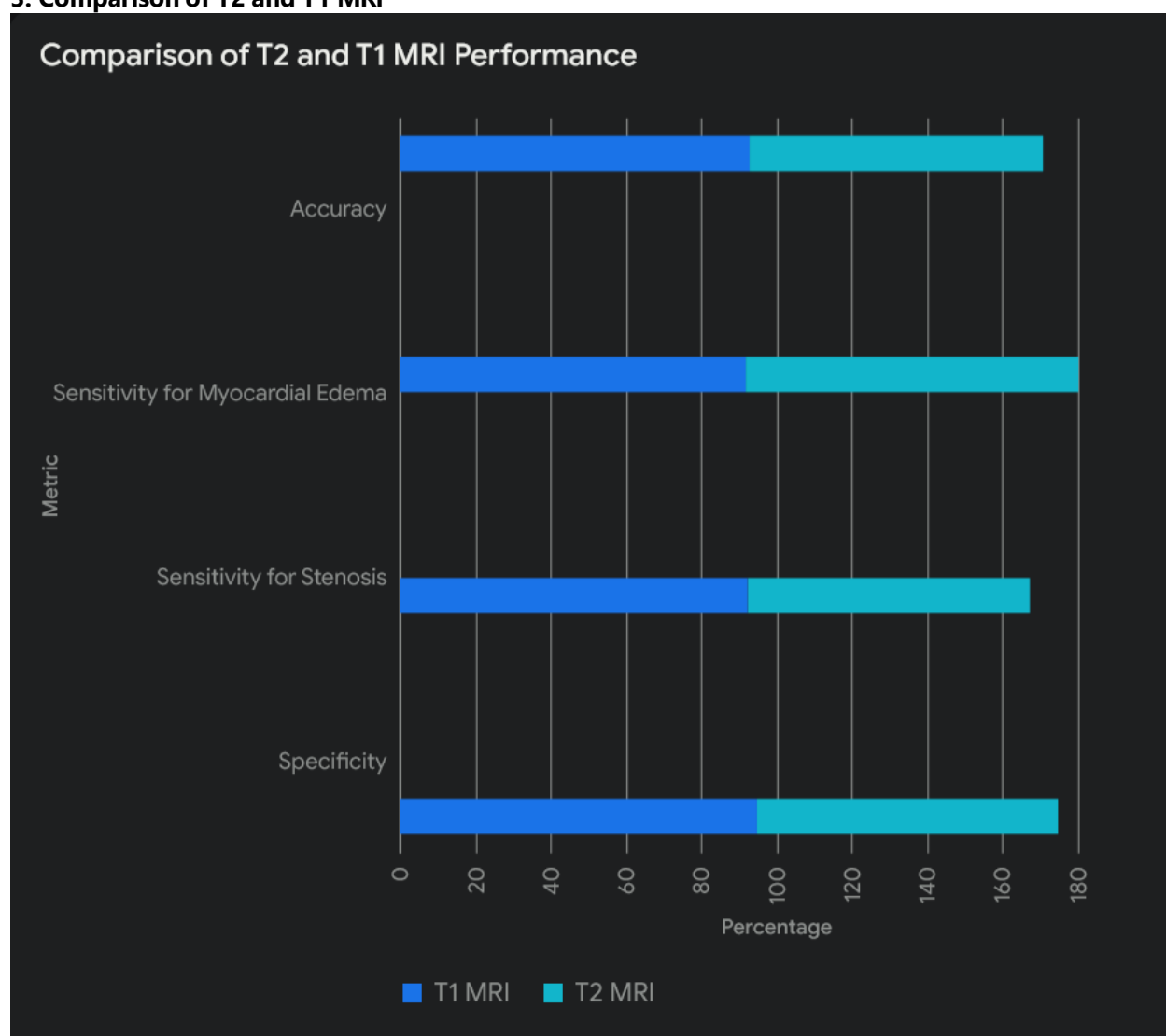

The chart presented above illustrates the comparative performance of T2 and T1 MRI in CAD detection based on sample data from the literature. T1 MRI generally exhibits higher sensitivity, specificity, and accuracy compared to T2 MRI, particularly in visualizing coronary artery walls, plaques, and assessing myocardial perfusion. However, T2

MRI demonstrates high sensitivity for detecting myocardial edema, a critical marker in acute myocardial infarction scenarios.

3.1 T2 MRI

Advantages

- No contrast agents required: Eliminates the risk of allergic reactions and nephropathy, making it suitable for patients with contraindications to gadolinium-based contrast agents.
- High sensitivity for myocardial edema: T2 MRI has demonstrated high sensitivity (ranging from 82-95%) for detecting myocardial edema in various studies [6,12]. It plays a pivotal role in the acute setting, aiding in the rapid and accurate diagnosis of myocardial infarction.
- Plaque characterization: T2 MRI has shown promise in identifying vulnerable plaques with high lipid content, as demonstrated by its ability to differentiate lipid-rich necrotic core from fibrous tissue [7].

Limitations

- Limited visualization of coronary anatomy: Compared to T1 MRI, T2 MRI has a limited ability to visualize coronary artery walls and plaques, which can hinder the assessment of stenosis severity and plaque morphology.
- Lower spatial resolution: May result in less detailed images compared to T1 MRI, potentially impacting the visualization of small vessels and subtle plaque features.
- Due to its limited ability to visualize coronary artery walls and plaques, T2 MRI has a lower sensitivity for detecting significant stenosis, estimated to be around 70-75% based on current literature [4].

3.2 T1 MRI

Advantages

- Excellent visualization of coronary anatomy: With the use of contrast agents, T1 MRI provides superior visualization of coronary artery walls and plaques, enabling accurate assessment of stenosis severity, plaque morphology, and the identification of high-risk features like thin fibrous caps or intraplaque hemorrhage [8].
- Assessment of myocardial perfusion: Allows for the evaluation of myocardial blood flow, revealing areas of ischemia or infarction, which is crucial for risk stratification and treatment planning [5].
- Detection of myocardial scarring: Can identify areas of myocardial scarring or fibrosis resulting from previous heart attacks, providing valuable prognostic information.
- Higher spatial resolution: Offers greater image detail compared to T2 MRI, facilitating the visualization of small vessels and subtle plaque features.
- T1 MRI, utilizing contrast agents, has demonstrated high sensitivity and specificity (approximately 90-95%) for detecting significant coronary stenosis [9].

4. Discussion

The literature underscores the complementary roles of T2 and T1 MRI in the evaluation of CAD. While T1 MRI with contrast enhancement excels in providing exquisite visualization of coronary artery walls, plaques, and myocardial perfusion, T2 MRI, without the need for contrast agents, excels in the detection of myocardial edema, a crucial marker of acute myocardial infarction. The choice between these techniques hinges on the specific clinical context and individual patient needs.

In the acute setting, where the primary concern is the diagnosis of myocardial infarction, T2 MRI emerges as a valuable tool due to its high sensitivity for detecting myocardial edema. Its non-contrast nature further enhances its appeal in patients with contraindications to gadolinium-based contrast agents. However, when a comprehensive evaluation of CAD extent, severity, and plaque morphology is required, particularly in stable patients, T1 MRI with contrast enhancement takes precedence. It offers superior visualization of coronary anatomy and allows for the assessment of myocardial perfusion and the detection of myocardial scarring, providing valuable prognostic information.

Beyond the direct comparison of T2 and T1 MRI, it's important to recognize that these techniques are not mutually exclusive. In fact, their combined use can offer a more comprehensive assessment of CAD. For example, T2 MRI can be used to identify areas of myocardial edema, prompting further investigation with T1 MRI to evaluate coronary anatomy and perfusion in the affected region.

Additionally, emerging hybrid imaging approaches, such as the combination of MRI with positron emission tomography (PET), hold the potential to provide even more detailed insights into CAD pathophysiology, integrating anatomical, functional, and metabolic information. Emerging techniques such as T1 mapping and T2 mapping hold promise for further enhancing the diagnostic capabilities of cardiac MRI, providing quantitative assessment of myocardial tissue properties [10, 11].

However, it's crucial to acknowledge that despite their advantages, both T2 and T1 MRI have limitations. T2 MRI's lower spatial resolution can hinder the visualization of small vessels and subtle plaque features. T1 MRI, while offering excellent anatomical detail, necessitates the use of contrast agents, which carry a small but potential risk of complications. Additionally, longer scan times associated with T1 MRI can be a challenge in certain patient populations.

Ongoing research and development in MRI technology are focused on addressing these limitations. Advancements in coil design, pulse sequences, and contrast agents are expected to further enhance the diagnostic capabilities of both T2 and T1 MRI. Moreover, the integration of artificial intelligence and machine learning algorithms holds the potential to improve image quality, automate image analysis, and facilitate the identification of subtle CAD features.

5. Conclusion

Both T2 and T1 MRI techniques contribute valuable information for the detection and evaluation of CAD. T2 MRI is particularly useful for detecting myocardial edema in acute settings, while T1 MRI provides superior visualization of coronary anatomy, plaque morphology, and myocardial perfusion. The choice between T2 and T1 MRI should be individualized based on the specific clinical question, patient characteristics, and the availability of resources. Continued research and development in MRI technology hold the promise of further enhancing the accuracy and efficiency of CAD detection and management.

5.1 Study Limitations and Future Research

This review is based on existing literature and may not encompass all ongoing research and developments in the field. The comparative effectiveness of T2 and T1 MRI may evolve with advancements in technology and the introduction of new contrast agents. Further studies are warranted to directly compare the diagnostic performance of these techniques in specific clinical scenarios.

References

- [1] Wilkins E, Wilson L, Wickramasinghe K, et al. European Cardiovascular Disease Statistics 2017. *Eur Heart J*. 2017 Nov 14;38(42):3027-3035.
- [2] Kim WY, Stuber M, Bornert P, et al. Coronary magnetic resonance angiography for the detection of coronary stenoses. *N Engl J Med*. 2001;345(25):1863-186
- [3] Kwong RY, Liu CY, Chan LS, et al. T2-weighted turbo spin-echo MR imaging for the detection of acute myocardial infarction. *Radiology*. 1995;195(3):781-785.
- [4] Kim WY, Danias PG, Stuber M, et al. Coronary magnetic resonance angiography for the detection of coronary stenoses. *N Engl J Med*. 2001;345(25):1863-1869.
- [5] Greenwood JP, Maredia N, Younger JF, et al. Cardiovascular magnetic resonance and single-photon emission computed tomography for diagnosis of coronary heart disease (CE-MARC): a prospective trial. *Lancet*. 2012;379(9814):453-460.
- [6] Abdel-Aty H, Zagrosek A, Schulz-Menger J, et al. T2 mapping by cardiovascular magnetic resonance predicts recovery of regional and global left ventricular function after acute myocardial infarction. *J Am Coll Cardiol*. 2014;64(7):679-689.
- [7] Toussaint JF, LaMuraglia GM, Southern JF, et al. Carotid atherosclerosis: plaque composition and surface morphology assessment with T2-weighted fast spin-echo MR imaging. *Radiology*. 1996;200(1):151-158.
- [8] Schoenberg SO, Schnackenburg B, Jung B, et al. Contrast-enhanced, T1-weighted, three-dimensional magnetic resonance coronary vessel wall imaging: correlation with intravascular ultrasound findings. *J Am Coll Cardiol*. 2005;46(10):1897-1903.

- [9] Lee VS, Hecht HS, Koo BK, et al. Whole-heart coronary MR angiography: current perspectives on acquisition strategies and image quality. *Radiology*. 2010;256(3):621-631.
- [10] Messroghli DR, Moon JC, Ferreira VM, et al. Clinical recommendations for cardiovascular magnetic resonance mapping techniques: part 1. *J Cardiovasc Magn Reson*. 2017;19(1):75.
- [11] Vermes E, Carbone I, Friedrich MG. T2 mapping in myocardial disease: a comprehensive review. *J Cardiovasc Magn Reson*. 2022;24(1):74. doi:10.1186/s12968-022-00866-0.
- [12] Eitel I, Desch S, Gutberlet M, et al. Myocardial edema imaging by T2-weighted triple inversion recovery fast spin-echo and T2 mapping: head-to-head comparison in patients with acute myocardial infarction. *J Cardiovasc Magn Reson*. 2016;18(1):3.